




Imaging Signatures of Glioblastoma Molecular Characteristics: A Radiogenomics Review

Anahita Fathi Kazerooni, PhD,^{1,2}  Spyridon Bakas, PhD,^{1,2,3} 
Hamidreza Saligheh Rad, PhD,⁴  and Christos Davatzikos, PhD^{1,2*}

Over the past few decades, the advent and development of genomic assessment methods and computational approaches have raised the hopes for identifying therapeutic targets that may aid in the treatment of glioblastoma. However, the targeted therapies have barely been successful in their effort to cure glioblastoma patients, leaving them with a grim prognosis. Glioblastoma exhibits high heterogeneity, both spatially and temporally. The existence of different genetic subpopulations in glioblastoma allows this tumor to adapt itself to environmental forces. Therefore, patients with glioblastoma respond poorly to the prescribed therapies, as treatments are directed towards the whole tumor and not to the specific genetic subregions. Genomic alterations within the tumor develop distinct radiographic phenotypes. In this regard, MRI plays a key role in characterizing molecular signatures of glioblastoma, based on regional variations and phenotypic presentation of the tumor. Radiogenomics has emerged as a (relatively) new field of research to explore the connections between genetic alterations and imaging features. Radiogenomics offers numerous advantages, including noninvasive and global assessment of the tumor and its response to therapies. In this review, we summarize the potential role of radiogenomic techniques to stratify patients according to their specific tumor characteristics with the goal of designing patient-specific therapies.

Level of Evidence: 5

Technical Efficacy: Stage 2

J. MAGN. RESON. IMAGING 2019.

GLIOBLASTOMA (GBM) is the most frequently occurring primary malignant brain tumor in adults, with a median patient survival of 12–15 months,¹ which has moderately improved lately due to the emergence of tumor treatment fields.² Only about 5% of patients survive past 5 years from the time of diagnosis.³ GBM is identified with distinctive features of local invasion and diffuse infiltration into the surrounding brain tissue,⁴ significant genomic instability, cellular proliferation, robust angiogenesis, resistance to apoptosis, and a tendency for necrogenesis.^{5,6} This leads to a high likelihood of recurrence, poor response to treatment, and morbidity.

Surgical resection is not curative for glioblastoma, and even after gross total resection of the apparent tumor followed

by radiotherapy with concurrent and adjuvant chemotherapy, tumor progression occurs.⁷ One of the main reasons for treatment failure in glioblastoma lies in notable cytological and genetic intratumor heterogeneity.⁸ It has been indicated that various genetic subpopulations cohabit within glioblastoma (ie, there exists spatial genetic heterogeneity), which trigger different radiographic appearances and hinder therapies that do not account for the whole cohabiting tumor subpopulations in a tumor.^{9,10}

Over the past decade, the advent of gene expression profiling has provided new insights about the molecular and mutational profile of glioblastoma.¹¹ Accordingly, a growing body of evidence has shown that "integrated" histological and

View this article online at wileyonlinelibrary.com. DOI: 10.1002/jmri.26907

Received May 30, 2019, Accepted for publication Aug 9, 2019.

*Address reprint requests to: C.D., Richards Medical Research Laboratories, 3700 Hamilton Walk, 7 floor, Philadelphia, PA 19104.

E-mail: christos.davatzikos@penncmedicine.upenn.edu

From the ¹Center for Biomedical Image Computing and Analytics (CBICA), University of Pennsylvania, Philadelphia, Pennsylvania, USA; ²Department of Radiology, Perelman School of Medicine, University of Pennsylvania, Philadelphia, Pennsylvania, USA; ³Department of Pathology and Laboratory Medicine, Perelman School of Medicine, University of Pennsylvania, Philadelphia, Pennsylvania, USA; and ⁴Quantitative MR Imaging and Spectroscopy Group (QMISG), Research Center for Molecular and Cellular Imaging, Tehran University of Medical Sciences, Tehran, Iran

molecular (phenotypic and genotypic) features are required for diagnosis of diffuse gliomas, which led to the 2016 central nervous system (CNS) World Health Organization (WHO) consensus for more accurate diagnosis and reduced inter-observer variability.¹² This is useful for improved tumor classification and better harmonization of patient cohorts for identification of patients most likely to respond to targeted therapies.

For gene expression profiling of the tumors, biopsy or surgical resection is required. Biopsies are usually prone to sampling errors and cannot provide a comprehensive molecular characterization within the tumor.¹³ Radiogenomics is a relatively new paradigm formed to noninvasively obtain tumor molecular characteristics (eg, gene expression profiles or mutations) by virtue of the tumor's radiophenotypic signature.^{14,15} In addition to preoperative assessments, radiogenomics can be immensely helpful in monitoring longitudinal changes of the tumor in response to treatments and adaptation of treatment strategies.¹⁶ Magnetic resonance imaging (MRI), as an indispensable diagnostic tool for neuro-oncology, has provided a platform for genomics studies through radiogenomics.

This review discusses the role and potential of MRI in radiogenomic studies for analysis of patients diagnosed with glioblastoma. We first start with a brief introduction of genomics of glioblastoma and the principle of radiogenomics, followed by an overview of the findings of radiogenomic studies. Consequently, the considerations and challenges of current radiogenomic studies, as well as future directions, are discussed.

Genomics of Glioblastoma

Genomics has the potential to contribute in the management of glioblastoma in several ways, including aiding in precise diagnosis, identification of targetable driver mutations, clinical trial design, and subtyping.¹¹ The use of molecular information led to the genetic and clinical distinction of primary (or de novo) from secondary glioblastoma, which arise from lower grades. Specific genetic alterations are different in primary and secondary glioblastoma: the *IDH1* mutation is particularly frequent in secondary glioblastoma and young patients. It is therefore used as a diagnostic marker of secondary glioblastoma, and provides superior information to clinical and/or pathological data.¹⁷ Furthermore, *TP53* mutations are highly common in secondary glioblastoma, while epidermal growth factor (receptor) (*EGFR*) overexpression is frequent in primary ones. Additionally, *EGFR* amplification, *PTEN* mutation, and loss of chromosome 10 are predominant in primary glioblastoma.^{18,19} Genomic profiling further facilitates the diagnosis by rectifying pathological findings and prognosis²⁰ through DNA methylation stratification, both of

which can immensely affect the treatment plan, eg, by avoiding chemotherapy.²¹

Genomic information can also be helpful in the identification of mutations favorable for targeted, personalized therapies, and in homogenizing patient populations in clinical trials. Although there have been rare encouraging cases, most of the designed targeted therapies have failed to make improvements in the management of glioblastoma.^{11,22} Molecular biomarkers could aid the oncologists in prescribing chemotherapy regimens that are most effective according to the given mutations or to enroll patients in relevant clinical trials.

The advent of technologies that can measure genomic information in cancer has raised the hopes for finding biomarkers that predict resistance to traditional therapies.²³ While molecular analyses are worthwhile for the stratification of glioblastoma patients, there are challenges in their application when put into practice. The analysis is dependent on the tissue samples obtained by surgical resection or biopsy procedure, and therefore limited by the time at which the tissue is collected and the spatial location of the sampled tissue within the heterogeneous tumor. Furthermore, suboptimal genomic analysis techniques, the type, cost, and depth of coverage of the assay can impose challenges in multiinstitutional clinical trials.²⁴ MRI is a versatile tool that can aid in noninvasive uncovering of genomic alterations before biopsy or surgery and guiding targeted biopsies. It can be further incorporated in the whole management spectrum from detecting patient-specific therapeutic targets, monitoring treatment response, and prognosis.

Radiogenomics of Glioblastoma

Imaging genomics (or radiogenomics) can be performed to either understand any possible molecular associate of a specific radiographic phenotype, or indicate how a particular genomic variation might impact the imaging traits of the tumors.^{15,16,25} Radiogenomic studies are either exploratory or hypothesis-driven.¹⁶ In exploratory studies, a variety of imaging features are tested against several genomic alterations. On the other hand, in hypothesis-driven studies, for a specific genetic variation (gene mutation or pathway alteration), relevant radiophenotypes are evaluated.

A radiogenomic study should ideally be designed based on a systematic approach comprised of several steps: 1) image acquisition; 2) image postprocessing, including noise/artifact reduction, intensity and/or orientation standardization, coregistration of the multiparametric MRI scans; 3) region-of-interest (ROI) definition using manual annotation or (semi-) automatic segmentation; 4) feature extraction based on human-engineered (conventional radiomics) or deep-learning approaches; and 5) data analysis for prediction of tumor genomics, involving machine/deep-learning methods for feature selection, classification, and crossvalidation. There are

numerous leading review articles with detailed descriptions of these steps.^{8,26,27} A schematic flow-graph of a radiomics study is illustrated in Fig. 1 and the radiogenomic studies designed according to this workflow are summarized in Table 1.

While the mentioned analytical strategy should preferably be undertaken, there are only a few radiogenomics studies that have been carried out with this design. Here, we provide an overview of the radiogenomics studies according to their exploratory or hypothesis-based design, and their molecular characteristic of interest.

Exploratory Studies

Most of the existing radiogenomic studies are intended to establish relationships between the tumor radiographic characteristics (eg, tumor enhancement volume, necrotic extent) and gene expression profiles or pathways. These exploratory studies aimed to build foundations for the best research design, data collection, and analysis to help in developing relevant hypotheses for future studies. As exploratory studies seek to find relevant mutations that may produce distinctive radiographic phenotypes, we have summarized the overview of these studies based on their investigated radiophenotypic characteristics.

TUMOR CORE. Van Meter et al²⁸ explored intratumor genetic variations in regions located in the periphery of enhancing mass on contrast-enhanced T₁-weighted MRI

(T₁CE) and a poorly-enhancing central tumor core. Using microarray technology, RNA sequencing was performed for specimens collected intraoperatively from the tumor periphery and the necrotic or pre-necrotic regions, via image-guided stereotactic biopsies. Significant differences were found for therapeutic targets like *EGFR* and vascular endothelial growth factor (*VEGF*). The results were suggestive of the existence of spatial variations in intratumor glioblastoma regions, with the enhancing tumor periphery having an increased expression of genes involved in proliferation and invasion events, and the poorly-enhancing and low perfused core having an elevated rate of expression for hypoxia-induced genes.

In a study by Diehn et al²⁹ on 22 patients who underwent stereotactic localized biopsy sampling, the gene-expression profiles were shown to be discriminant between contrast-enhancing and nonenhancing tissues. Furthermore, an infiltrative subtype of glioblastoma, which was specified by the presence of an infiltrative pattern in the edematous region, was significantly associated with the genes involved in CNS development and gliogenesis. This finding suggested a possibility of shared gene-expression programs between infiltrative glioblastoma subtype and glial progenitors or CNS stem cells. The tumor's mass effect was shown to be correlated with the genes associated with proliferation, and contrast enhancement on T₁CE images was shown to be related to the genes involved in hypoxic processes.

Typical Workflow of Radiogenomic Studies

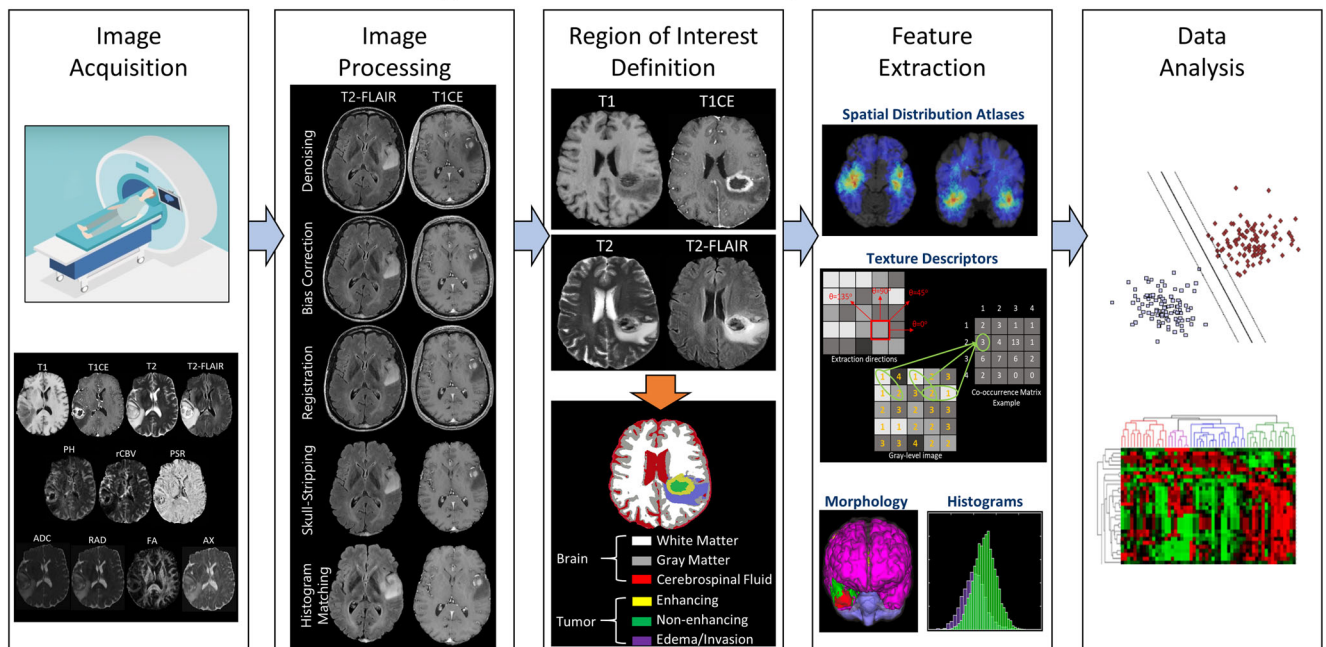

FIGURE 1: A representation of the proper workflow of a radiomic study, which includes the following steps: 1) image acquisition; 2) image processing, including noise/artifact reduction, intensity and/or orientation standardization, coregistration of the multiparametric MRI scans; 3) ROI definition using manual annotation or (semi-)automatic segmentation; 4) feature extraction based on human-engineered (conventional radiomics) or deep-learning approaches; and 5) data analysis, involving machine/deep-learning methods for feature selection, classification, and crossvalidation. Radiogenomics studies should ideally follow the same workflow, with genomics of glioblastoma as their endpoint.

TABLE 1. Summary of Radiogenomic Studies That Have Undertaken the Systematic Workflow (According to Fig. 1)

Study	MRI techniques	Molecular characteristic(s)	Number of patients in the cohort
Itakura et al, 2015 (33)	T1CE	Multiple signaling pathways	$n = 265$ (development cohort ($n = 121$), validation cohort ($n = 144$))
Kickingreder et al, 2016 (112)	T1w, T1CE, T2w, T2-FLAIR, DWI, DSC-MRI	Molecular subtypes (mesenchymal, RTK 1 "PDGFRA," RTK II "classic," IDH1, G34) and multiple genes (MGMT, EGFR, PDGFRA, MDM4, CDK4, PTEN, CDKN2A, NF1, Rb1)	$n = 152$
Korfatis et al, 2016 (72)	T1w, T1CE, T2w	MGMT methylation	$n = 155$
Macyszyn et al, 2016 (118)	T1w, T1CE, T2w, T2-FLAIR, DTI, DSC-MRI	Verhaak's molecular subtypes	$n = 99$
Kickingreder et al, 2017 (74)	T1w, T1CE, T2-FLAIR	MGMT methylation	$n = 181$ (discovery set ($n = 120$), validation set ($n = 61$))
Li et al, 2018 (73)	T1w, T1CE, T2w, T2-FLAIR	MGMT methylation	$n = 193$ (primary cohort ($n = 133$), validation cohort ($n = 60$))
Beig et al, 2017 (87)	T1CE, T2w, T2-FLAIR	Hypoxia pathways	$n = 115$ (training set ($n = 85$), independent validation set ($n = 30$))
Bakas et al, 2018 (103)	DSC-MRI	EGFRvIII	$n = 142$ (discovery cohort ($n = 64$) and replication cohort ($n = 78$))
Akbari et al, 2018 (104)	T1w, T1CE, T2w, T2-FLAIR, DTI, DSC-MRI	EGFRvIII	$n = 129$ (discovery cohort ($n = 75$) and replication cohort ($n = 54$))
Rathore et al, 2018 (34)	T1w, T1CE, T2w, T2-FLAIR, DTI, DSC-MRI	Verhaak's molecular subtypes	$n = 261$ (discovery cohort ($n = 208$), validation cohort ($n = 53$))
Chang et al, 2018 (52)	T1w, T1CE, T2w, T2-FLAIR	IDH1, MGMT, 1p/19q codeletion	$n = 259$

Pope et al³⁰ compared gene expressions based on *DNA* microarrays between incompletely-enhancing (IE) and contrast-enhancing (CE) tumors in newly diagnosed glioblastoma. Seventy-one genes, including proangiogenic and edema-related genes, including *VEGF*, showed overexpression in CE compared with IE glioblastoma. Several genes related to primary glioblastoma were expressed in CE, while a few genes related to secondary glioblastoma showed expression in IE glioblastoma, with the latter event being associated with longer survival.

Analysis of copy number variation in multicentric glioblastoma (defined by the presence of multiple foci of contrast enhancement on T₁w images or multiple isolated lesions with high signal intensity on T₂-fluid attenuated inversion recovery [FLAIR] images) has revealed dissimilar gene expression profiling and signaling pathways in different foci of multicentric glioblastoma, which is suggestive of high intrapatient heterogeneity of molecular characteristics.³¹

The volume of CE tumor on MRI, in addition to clinical and genomics factors (*HRAS* copy number variation) has

also been reported to provide an accurate prognosis of survival in a cohort of 102 glioblastoma tumors.³²

Most of the radiogenomic studies have been carried out using correlation and/or statistical significance assessment. The first group to explore the relationship of radiophenotypes with molecular pathways using a machine-learning approach was Itakura et al.³³ They included a multiinstitutional cohort of 265 GBM patients (development cohort [$n = 121$], validation cohort [$n = 144$]), and calculated 388 image features from T₁CE images. Three imaging phenotypes were identified using a clustering algorithm: premultifocal, spherical, and rim-enhancing. The premultifocal imaging phenotype with the worst survival was significantly associated with the *c-Kit* stem cell factor receptor pathway. The spherical phenotype with intermediate survival was linked to downregulation of 21 pathways, including *VEGFR* and *PDGFR- α* signaling. The rim-enhancing phenotype with the favorable survival was differentiated by the upregulation of 31 pathways, including *PDGFR- β* ; signaling and many of the downregulated pathways in spherical phenotype, such as *VEGFR* signaling. This was further evaluated by Rathore et al,³⁴ who found a relationship between these imaging subtypes with Verhaak's molecular subtypes of glioblastoma tumors.³⁵

PERITUMORAL EDEMATOUS/TUMOR-INFILTRATED TISSUE. The high amount of nonenhancing peritumoral edematous/tumor-infiltrated tissue (appeared as hyperintense region on T₂-FLAIR images) was used as the imaging characteristic in exploration of gene associations in a study by Zinn et al.³⁶ They suggested that this edema/cellular invasion phenotype exhibits the upregulated *PERIOSTIN* (*POSTN*) gene set and downregulated miR-219, which was predicted to bind to and regulate *POSTN*. The expression of *POSTN* was related to poor overall and progression-free survival. In a consecutive study, they proposed that the combination of tumor volume, age, and *KPS* (*VAK*) can provide a 3-point scoring system for classification of glioblastoma.³⁷ They showed that the group with good prognosis (the so-called *VAK-A*) was significantly associated with *p53* activation and favorable *MGMT* promoter methylation status, as compared with the poor prognosis class (*VAK-B*).

Jamshidi et al³⁸ carried out a preliminary study on 23 glioblastoma patients and showed an association of vasogenic edema with the phosphoinositide 3-kinase (*PI3K*) signaling network, and a correlation of subventricular zone (*SVZ*) involvement with Ras oncogene family members.

NECROTIC CORE. In a study on necrotic volumes extracted from MRI scans of 99 glioblastoma patients (30 female, 69 male), Colen et al³⁹ identified gender-specific molecular mechanisms for cell death (*TP53* apoptotic in male patients, *MYC* oncogenic in female patients), suggesting the importance of including sex as a covariate in analyzing molecular

data, designing clinical trials, and planning therapies. This was one of the first radiogenomic studies highlighting sex-related variations in genomics and imaging characteristics of glioblastoma.

Using a correlation approach, Grossman et al⁴⁰ demonstrated association of necrotic volume with apoptosis and immune response, CE volume with signal transduction, and peritumoral edematous/tumor-infiltrated tissue with homeostasis.

DIFFUSION RESTRICTION. Cui et al⁴¹ conducted a multiinstitutional study, in which high-risk volume (HRV) of glioblastoma, defined as the region with low cellularity according to the apparent diffusion coefficient (ADC) map and high enhancement on T₁w images, was tested against *MGMT* methylation status, and mutation status of multiple genes. HRV was not predictive of *MGMT* methylation status but their combination served as a strong predictor of the overall survival. Furthermore, HRV was significantly higher in the *PIK3CA*-mutant compared with the wildtype group.

Zinn et al⁴² studied ADC values in the nonenhancing tumor (NE) portion of the tumor, based on T₂-FLAIR images, in 35 glioblastoma patients and found that more diffusion restriction (lower ADC values) in the peritumoral edematous/tumor-infiltrated tissue was correlated with distinct genomic networks and differentially-expressed genes that play a role in invasion.

Heiland et al⁴³ investigated the role of diffusion tensor imaging (DTI)-derived parameters in identification of gene expression pathways in 21 patients who underwent a neuro-navigated biopsy operation. In the CE tumor region, fractional anisotropy (FA) was strongly associated with activation of epithelial-to-mesenchymal transition pathway and glioblastoma with high FA had a worse prognosis; mean diffusivity (MD) was linked to the genes related to neural function and higher MD was suggestive of more favorable prognosis.

ANGIOGENESIS. Barajas et al⁴⁴ collected multiple biopsies from CE and peritumoral nonenhancing regions. They observed elevated cerebral blood volume (CBV) and peak height (PH) values, and decreased percentage of signal recovery (PSR) and ADC values within CE regions. According to RNA expression patterns obtained by microarray analysis, 6653 genes were differentially expressed between the two biopsy specimen groups (CE vs. NE). Genes associated with mitosis, angiogenesis, and apoptosis were significantly upregulated in CE regions as compared with NE parts. Heiland et al⁴⁵ showed that vessel size (VS) is highly related to hypoxia, and epithelial growth factor (EGF) pathway and epithelial-to-mesenchymal-transition (EMT) were strongly linked to CBV. CBV and cerebral blood flow (CBF)-related radiomic features have been shown to be significantly related to upregulation of *PDGF*, *EGFR*, and *VEGF* pathways and

downregulation of the *PTEN* pathway in a study by Kong et al.⁴⁶

METABOLIC FUNCTION. Only a handful of exploratory studies have investigated magnetic resonance spectroscopy (MRS) in association with genomic data. In a study on 20 glioblastoma patients, Heiland et al⁴⁷ explored the relationship between the concentration of metabolites derived from MRS and gene expression pathways. They found that gene expression pathways associated with oligodendrocytic and neural development were significantly correlated with N-acetylaspartate metabolite (nNAA) metabolite (NAA in the tumor normalized to the contralateral healthy tissue); high creatine metabolite (nCr) was found to be correlated with proneural glioblastoma subtype, and low nCr was related to mesenchymal subtype; glutamate and glutamine metabolite (nGlx) was significantly linked to the gene expression profiles involved in hypoxia and cytoskeletal processes; low nGlx was associated with neural subtype, and its high value was related to the classical subtype. Patients with higher nNAA showed longer progression-free survival.

Hypothesis-Driven Studies

Hypothesis-driven studies on glioblastoma are carried out given a certain hypothesis, based on the assumption of variations of one or more genes, pathways, or molecular subtypes, and through exploration of the relevant radiophenotype that best represents the assumed genomics alteration. Glioblastoma harbors around 60 mutations; however, many of these mutations are only "passengers" and only a few are driver mutations,⁴⁸ which will be explained further.

In what follows, we categorized the studies based on the mutation of a gene of interest with a focus on the genes that are most relevant for diagnosis and/or targeted therapies, signaling pathways, or molecular subtypes in glioblastoma. A summary of the most repeatable imaging findings for molecular signatures can be found in Table 2.

ISOCITRATE DEHYDROGENASE1 (IDH1). The IDH1 enzyme, found primarily in the cytoplasm and peroxisomes, which are cellular structures that process numerous molecule types, convert isocitrate to ketoglutarate. This leads to production of the NADPH molecule, which is important for many cellular processes, such as producing energy, and protecting cells from harmful molecules called reactive oxygen species. The *IDH1* gene is responsible for providing instructions for producing the IDH1 enzyme. The *IDH1* mutation produces an oncometabolite called 2-hydroxy-glutarate (2-HG), which in turn affects hypoxia inducible factor 1 α (*HIF-1 α*). In glioblastoma, an elevation of *HIF-1 α* is a factor in progression of tumor.^{49,50} *IDH1* mutations are frequent in younger patients with grade II gliomas or secondary glioblastoma, and are generally found to have more favorable

prognosis, with increased overall and progression-free survival than *IDH1*-wildtype tumors.⁴⁹⁻⁵¹ *IDH1* status has been included in the WHO 2016 classification guidelines, due to its significant prognostic importance in stratifying gliomas.

Several radiogenomic studies have suggested connections between the *IDH1* mutation with radiophenotypic appearance of glioblastoma. Chang et al⁵² demonstrated that small regions of enhancement and a larger proportion of nonenhancing tumor, cysts with low T₁, and suppressed T₂-FLAIR signal intensity, and well-defined tumor margins are more predictive of *IDH1*-mutant tumors. Similarly, another research study suggested that large regions of NE tumor can predict *IDH1* mutations.⁵³ Hong et al⁵⁴ indicated that *IDH1*-mutant patients have a larger volume of abnormality on T₂-weighted (T_{2w}) and a higher ratio of the T_{2w} to T₁CE volumes. Additionally, higher mean *nADC* and longer progression-free survival was observed for *IDH1*-mutant tumors compared with wildtype. Yamashita et al⁵⁵ studied 55 patients (11 patients with *IDH1* mutations) and proposed that absolute tumor blood flow (derived from the CBF maps of arterial spin labeling [ASL] imaging), relative tumor blood flow (the ratio of CBF in the tumor ROI compared with contralateral normal tissue), necrosis area, and percentage of cross-sectional necrosis area inside the enhancing lesion (the proportional area of no enhancement within the largest cross-sectional area of enhancement) were significantly higher in the *IDH1*-wildtype group than in the mutant group. No significant differences were found for minimum or mean ADC values in the enhancing regions of the tumor (T₁CE enhancement).

With regard to tumor location, researchers have reported somewhat similar findings: In the work by Carrillo et al,⁵³ *IDH1* tumors occurred more in the frontal lobe, which was also verified by Ellingson et al,⁵⁶ who showed the prevalence of *IDH1*-mutant tumors in the left frontal lobe. In a study of a mixture of different glioma grades, Altieri et al⁵⁷ demonstrated that *IDH1* mutations occur mainly in the right hemisphere and for *IDH1*-wildtype glioblastoma, temporal lobe is the main area of incidence (249 gliomas; 221 HGG and 28 LGG). Conversely, in another study of lower grade (199 grade II/III) gliomas on the lesion location for *IDH1/2* and *TERT* mutations, Arita et al⁵⁸ reported frontal, insular, and temporal lobes as the incidence locations of *IDH1/2* mutants. Tejada Neyra et al⁵⁹ used a voxel-based lesion symptom mapping (VLSM) analysis, and investigated the association of several key genes with tumor location. They found a predominance of the *IDH1* mutation in the frontal lobe adjacent to the rostral extension of the lateral ventricles both with lower-grade gliomas and glioblastoma. Overall, *IDH1* mutations seem to be more frequently occurring in the frontal lobe.

As mentioned earlier, 2-hydroxy-glutarate (2HG) is an oncometabolite that has a key role in altering the *HIF1A* levels leading to switching the tumor cell functions towards progression and malignancy. The *IDH1* mutation leads to production of 2HG and increasing evidence supports 2HG to

TABLE 2. Summary of MRI Phenotypes That Have More Repeatedly Been Reported in Radiogenomics Studies to Be Associated With Specific Molecular Signature(s)

Molecular signature(s)	MRI phenotype	Radiogenomic studies
IDH1 mutation	Large proportion of nonenhancing tumor compared to tumor enhancement	(52), (54)
	Higher CBF, large necrosis	(55)
	Frontal location of tumor	(53,56,57,59)
	Concentration of 2HG metabolite	(60-63)
MGMT promoter methylation	Higher K^{trans}	(70)
	Higher minimum ADC	(71)
	Higher proportion of nonenhancing tumor	(52)
	Left temporal lobe location of tumor	(56,76)
VEGF mutation	Contrast enhancement	(29)
	Heterogeneous edema	(87,88)
EGFR amplification of EGFRvIII mutation	Higher ratio of the volume of T2w to T1CE abnormality	(98,99)
	Higher diffusion restriction	(100,104)
	Elevated K^{trans} , rCBV, PH	(82,101-104)
Molecular subtypes		
Mesenchymal subtype	Lower ratio of the volume of T2w to T1CE abnormality	(111,117,119)
Proneural subtype	Lower contrast enhancement	(111,118)
Classic subtype	Lower intensity in the edema region	(119)

be an optimal biomarker of the *IDH1* mutation. Accumulation of *2HG* in the tumors with an *IDH1* mutation can be noninvasively detected in vivo by MRS,⁶⁰⁻⁶² which is ideal compared with biopsy, as it does not impose any risks to the patient and can be repeated; it can cover different tumorous regions and consider the normal-appearing brain as an internal reference tissue.⁶³ This method seems to present a unique example of MR-based noninvasive detection of a tumor biomarker that is biologically well-supported. However, accurate diagnosis based on this method is dependent on proper acquisition and quantification methods to avoid false-positive results.^{61,64}

O⁶-METHYLGUANINE-DNA METHYLTRANSFERASE (MGMT). *MGMT* is a protein coding gene that encodes O⁶-alkylguanine DNA alkyltransferase, which is a DNA repair enzyme. *MGMT* is crucial for genomic stability and is involved in cellular defense against mutagenesis and toxicity

from alkylating agents, which are potent carcinogens resulting in cell death, mutation, and cancer. Genome-wide methylation of *MGMT* may be associated with carcinogenesis and tumor progression, silencing of tumor suppressors such as *TP53* and *P TEN*.^{65,66} Methylation of *MGMT* promoter occurs in 35–45% of malignant gliomas (WHO grades III and IV) and is an important predictive biomarker for the patient's response to alkylating chemotherapy in glioblastoma. Particularly, *MGMT* promoter methylation could affect the decision for adjuvant chemoradiotherapy and temozolomide treatment for elderly patients, as it could be too toxic for this patient population.⁶⁷ For elderly patients with *MGMT* methylated high-grade gliomas, when temozolomide treatment was adopted, the overall survival improved and for the unmethylated group, only radiotherapy is more efficient.⁶⁸ Progression time is proposed to be significantly longer in patients with *MGMT* promoter methylation (21.9 months) compared with the unmethylated group (9.2 months), and

pseudo-progression, which is a result of treatment-induced blood–brain barrier disruption, is more frequent in the *MGMT* methylated group. This in fact reflects the effectiveness of radiotherapy followed by temozolomide therapy for patients with an *MGMT* methylation and has been shown to increase the overall survival in this patient group.⁶⁹

Prediction of *MGMT* methylation status, based on MRI, seems to be challenging, but if successful it will provide a worthwhile noninvasive diagnostic methodology for patient stratification and treatment planning, compared with biopsy. In this regard, Ahn et al⁷⁰ found that *MGMT* methylation was not significantly associated with any features on conventional MRI or dynamic contrast-enhanced (DCE)-MRI-derived flux rate constant (K_{ep}) and extracellular volume ratio (V_e) or DTI-derived ADC and FA. However, the volume transfer constant (K^{trans}) was statistically higher in the *MGMT* methylated group. As methylated glioblastoma tumors indicate more favorable prognosis, the increased K^{trans} in the tumor for this group could be attributed to better penetration of the drugs, leading to a better response to treatment.

Rundle-Thiele⁷¹ indicated that minimum ADC was strongly correlated with *MGMT* status and its elevation was highly suggestive of methylation. According to Chang et al,⁵² for the *MGMT* methylated group heterogeneous nodular enhancement, presence of eccentric cyst, higher portion of nonenhancing tumor with cortical involvement, and slight frontal location dominance can be observed. Texture features from T_2w imaging in a work by Korfiatis et al⁷² could predict *MGMT* methylation status in 155 patients with 85% accuracy, whereas Li et al⁷³ built a radiomic model with an accuracy of 80% based on features extracted from a combination of T_1w , T_1CE , T_2w , and $T_2-FLAIR$ images for prediction of *MGMT* status in 133 patients.

Kickingereder et al,⁷⁴ in a study of 181 GBM patients, reported on the added value of radiomics to *MGMT* status and clinical information for improving the prediction of overall and progression-free survival of patients by around 10%. This was similarly verified by Bae et al.⁷⁵

The most frequent location of *MGMT*-methylated glioblastomas seems to be the left temporal lobe^{56,76} or the parietal lobe,⁵⁷ and the *MGMT* unmethylated group prevail in the insular lobe. *MGMT*-methylated tumors with an *IDH1* mutation mostly grows in the left frontal lobe.⁵⁶

PLATELET-DERIVED GROWTH FACTOR (PDGF). PDGFs and their receptors (PDGFRs) play a critical role in cell growth and division, blood vessel formation, proliferation of mesenchymal cells, cell migration, and response to damage. *PDGF* gene encodes receptor tyrosine kinases (RTKs), a type of cell surface receptor, which transmits signals from cell surface into the cell via signal transduction.^{77,78} Amplification of *PDGF* and *PDGFR* genes, rearrangement of *PDGFR- α* or overexpression of PDGF ligand, are the common mutations

in ~10% of glioblastoma.⁷⁹ *PDGF* expression has been shown to be associated with negative prognostic markers of glioblastoma, such as age and lack of the *IDH1* mutation.^{11,80}

A study by Gutman et al⁸¹ suggested that *PDGFR- α* could be predicted by the ratios of hyperintensity / total tumor volume and tumor bulk / total tumor volume on $T_2-FLAIR$ images. Hu et al⁸² collected 81 tissue samples using a neuro-navigation biopsy procedure from 18 GBM patients and investigated the differences between gene mutations in the enhancing tumor and brain around tumor based on multiparametric MRI. *PDGFR- α* amplification was strongly linked to the texture feature belonging to discrete orthonormal Stockwell transform (DOST) and gray-level co-occurrence matrix (GLCM) categories, derived from isotropic diffusion maps (p), and moderately correlated to DOST texture on echo-planar imaging (+contrast) (EPI + C) images.

VASCULAR ENDOTHELIAL GROWTH FACTOR (VEGF). In glioblastoma, neoangiogenesis is a crucial physiologic process to ensure the existence of an adequate blood supply for proliferation, survival, and invasion of tumor cells. The *VEGF* and its receptor (*VEGFR*), which belong to the *PDGF* supergene family, is among the dominant proangiogenic factors regulating angiogenesis in gliomas. *VEGF* expression in glioblastoma occurs mostly in the vicinity of necrotic and hypoxic regions through hypoxia-dependent and -independent mechanisms. Hypoxia is observed in the regions deprived of oxygen, leading to accumulation of hypoxia inducible factor-1 α (HIF-1 α), which activates several hypoxia-related genes, including *VEGF*. The hypoxia-independent mechanism of *VEGF* upregulation acts through dysregulated activation of mitogenic and survival pathways.^{83–85} Several antiangiogenic drugs and therapies for inhibition of *VEGF(R)* have been developed and are undergoing clinical trials or approved (bevacizumab, as an anti-*VEGF-A* humanized monoclonal antibody) for treatment of glioblastoma. However, these drugs have shown no benefit for improving the overall survival.⁸⁶

In a preliminary study, Diehn et al²⁹ showed that contrast enhancement was associated with the activation of tumor hypoxia genes (including *VEGF*). Beig et al^{87,88} performed RNA sequencing for 21 gene expression profile that are associated with hypoxia. Three clusters of low, medium, and high hypoxia index were identified to be correlated with radiomic features. Texture features that quantify structural heterogeneity within edema region on T_1w and T_2w images, and features that represent the edges and ripples in the enhancing tumor region on $T_2-FLAIR$ images, were significantly associated with the hypoxia enrichment score.

With a different perspective about the connection between fractal features of volumetric contrast enhancement regions on T_1CE and tumor genomics, Miller et al⁸⁹ calculated fractal pattern features from 39 GBMs. They showed significant correlations of high fractal dimension with

mitochondrial respiration / adenosine triphosphate (ATP) production pathways and increased *VEGF* expression. They concluded that the complexity of contrast enhancement represented by variations in fractal features is linked to the genetic pathways of a shift to glycolytic metabolism and *VEGF* expression.

EPIDERMAL GROWTH FACTOR RECEPTOR (EGFR). EGFR is a cell surface protein and a transmembrane tyrosine kinase receptor, present in epidermal cells, and is a key factor in regulating cell division and death. The *EGFR* gene encodes the EGFR protein to extend the membrane for one end to remain inside and the other to project outside. This allows the protein to attach to ligands for receiving signals helpful for the cell to respond to the environment,⁹⁰ which follows by activation of a series of intracellular signaling cascades influencing apoptosis, angiogenesis, and invasion.

Overexpression or amplification of the *EGFR* gene is a feature of more aggressive primary glioblastoma (~60%) and is less frequent in secondary glioblastoma (~10%).⁹¹ The most common mutant of *EGFR* is called variant three (*EGFRΔIII*, or *EGFRvIII*), which results from deletion of exons 2 to 7 of the *EGFR* gene. This mutation has been suggested to be crucial in gliomagenesis and causes increased proliferation, motility, aggressiveness, and resistance to therapy for tumor cells.^{92,93}

Targeting *EGFR* has shown satisfactory outcomes for several cancers such as colorectal cancer, nonsmall-cell lung cancer, and pancreatic cancer. While being a "signature molecule" for glioblastoma, the reason behind unsuccessful application of *EGFR*-targeting drugs is still undetermined. It is suggested that the failure of *EGFR*-targeting therapies is attributed to drug delivery issues, numerous adaptive mechanisms, alternate pathway adaptation, and less relevance in the later stages of the disease.^{94,95}

EGFR amplification/overexpression occurs mostly in the infiltrating edges and is a factor for upregulating the genes that play a role in glioblastoma invasiveness.^{96,97} Thus, from an MRI standpoint, the infiltrating tumor subregions, especially in the edema, seem to harbor relevant radiographic signatures to *EGFR* amplification/overexpression. In 2005, Aghi et al⁹⁸ examined 75 patients with glioblastoma and found an increased value for T_2 (high intensity) to T_1 enhancement ratio, and fuzzier borders for tumors with *EGFR* amplification. This alteration can produce peritumoral edematous/tumor-infiltrated tissue and angiogenesis, facilitating tumor invasion into the surrounding tissue. This can be further explained by the less sharpness of tumor borders, indicating an indefinite border between active tumor and the peritumoral edematous/tumor-infiltrated tissue. In consistency, Bosnyak et al⁹⁹ suggested a lower T_1 contrast volume and lower T_1/T_2 volume for tumors with *EGFR* amplification. Diehn et al²⁹ showed that *EGFR* overexpression is significantly associated with a higher ratio of CE volume to necrotic core

volume. Conversely, Gutman et al⁸¹ found that the necrosis/CE ratio was significantly higher in *EGFR* mutants. In a research by Bale et al,¹⁰⁰ higher diffusion restriction was observed in tumors with *EGFR* amplification, while lesion enhancement was not specific for *EGFR* amplification.

EGFR alterations are linked to changes in neoangiogenesis and can be captured by MR perfusion-derived parameters. Arevalo-Perez et al¹⁰¹ tested 82 glioblastoma tumors with known status of *EGFRvIII* using DCE-MRI, and concluded that patients with *EGFRvIII* mutations showed increased relative plasma volume and K^{trans} . Gupta et al¹⁰² indicated that glioblastoma with *EGFR* amplification had higher rCBV and lower PSR, and those with *EGFRvIII* mutation had higher median rPH than the wildtypes.

Intratumoral spatial variation of the *EGFR* mutation has been explored in a few studies. Analysis of biopsy samples collected intraoperatively from CE tumor and NE tumor regions by Hu et al⁸² demonstrated that *EGFR* amplification is more prevalent in the CE tumor compared with the NE regions and it significantly correlates with texture features on rCBV maps (indicative of microvessel volume and angiogenesis) and a few features based on T_2w images (reflective of tissue water and edema). Bakas et al¹⁰³ proposed a peritumoral heterogeneity index derived from dynamic susceptibility-weighted contrast-enhanced (DSC)-MRI to characterize peritumoral infiltration and vascularization patterns in the close and distant regions to the CE tumor, and showed that this index serves as a noninvasive imaging signature for predicting *EGFRvIII* status.

In a machine-learning approach and using multiparametric MR images, Akbari et al¹⁰⁴ discovered that the *EGFRvIII* mutant group exhibits higher rCBV and PH scores associated with elevated neoangiogenesis, lower water concentration based on T_2 -FLAIR, and a lower ADC value related to dense and nonnecrotic regions. Furthermore, they found that *EGFRvIII* mutants occur more frequently in the frontal and parietal lobes, while the wildtype tumors are mostly located in the temporal lobe (Fig. 2). This finding was earlier reported by Bilello et al,¹⁰⁵ who found that *EGFRvIII* mutations are more prominent in the frontal lobe as compared with the wildtype tumors, which prevail in the right frontotemporal region. However, other findings about location of tumors with *EGFR* amplification or *EGFRvIII* mutation are contradictory with the aforementioned studies. For example, Ellingson et al⁵⁶ showed that tumors with *EGFR* amplification or *EGFRvIII* mutation occur most frequently in the left temporal lobe.

PHOSPHATE AND TENSIN HOMOLOG (PTEN). *PTEN* is a tumor suppressor gene that maps to the chromosomal region 10q23 and regulates cell division to avoid uncontrolled or rapid proliferation. It inhibits the growth factor signals from passing through the *PI3K/AKT* signaling pathway. The

encoded PTEN enzyme makes modifications to other proteins and lipids for removing phosphate groups. Furthermore, it triggers the apoptosis process, plays a role in cell migration, adhesion of cells to surrounding tissue, angiogenesis, and possibly helps in maintaining the genetic information of the cell. The aforementioned processes lead to the inhibition of excessive cell growth and tumor formation.⁹⁰ In most of the cancers, *PTEN* loss or downregulation is one of the most frequent mutations and has been suggested to be an early phenomenon in glioblastomas.¹⁰⁶ Some studies suggest that the *PTEN* mutation is linked to poor survival in patients with glioblastoma.^{107,108} *PTEN* loss is a rare incident in lower-grade tumors; rather, it is a sign of tumor progression into a more malignant form.¹⁰⁸

So far, *PTEN* has not been considered a therapeutic target individually. Early studies on antiproliferation therapy drugs suggested that *EGFRvIII*-mutant glioblastoma responds to *EGFR* inhibitors when their *PTEN* was intact.¹⁰⁹ Only recently, researchers have found a mechanism of resistance to therapies, ie, ionizing radiation and chemotherapy, which is moderated by phosphorylation of *PTEN* on tyrosine 240 (pY240) by fibroblast growth factor receptor (*FGFR*).¹¹⁰ Blocking Y240 phosphorylation in glioblastoma models in mice was shown to induce radiation sensitivity and increased survival.

Most of the few studies investigating imaging-*PTEN* mutation have been unsuccessful in indicating any radio-phenotype that can discriminate the glioblastoma with the *PTEN* mutation from the wildtype group.^{41,111,112} The only study with notable results seems to be the one carried out by Hu et al,⁸² where in a multiparametric MRI study of 81 tissue samples, collected by a neuro-navigation biopsy procedure from 18 GBM patients, strong correlation between *PTEN* loss and a texture category called local binary patterns (LBP) on T_2w images was shown. Furthermore, it was suggested that the loss or deletion of *PTEN* was more common in the

CE tumor tissue samples compared with brain around tumor (or the NE tumor component).

The tumors with a lack of loss of *PTEN* (*PTEN* wild-types) have been reported to occur most frequently in the left frontal lobe and the tumors with *PTEN* loss had a high likelihood of appearing in periventricular white matter regions near the posterior aspect of the left lateral ventricle,⁵⁶ although this has not been confirmed by other researchers.⁵⁹

SIGNALING PATHWAYS. The alterations such as deletions, amplifications, or other mutations in glioblastoma impact genes that function in certain signaling pathways that control the oncogenesis processes and orient the mutations within wider signaling networks that further support the progression of cancer.⁴⁸ Description of all signaling molecules and pathways involved in glioblastoma is out of the scope of this article. However, it is worthwhile to mention that the most frequently altered signaling pathways in glioblastomas are *RTK/PTEN/PI3K* (signal transduction), *p53* (stress response), and *Rb1* (cell cycle control) pathways.^{109,113}

Different signaling pathways have been tested against imaging traits. Liu et al¹¹⁴ identified an angiogenic subgroup of glioblastoma, in which pathways associated with angiogenesis and hypoxia are activated. These patients showed a significantly longer survival when treated with antiangiogenic therapies, suggesting a benefit of this targeted therapy for this patient subgroup. It has been suggested that radiologically-identified habitats (from a combination of low/high signal intensities on $T_1w/T_1CE/T_2w/T_2-FLAIR$ images) could relate to pathways and cellular processes such as phosphorylation of *STAT-1* and natural killer cell activity.¹¹⁵ The features quantifying the presence of edges, spots, and ripples (Law energy features) from the CE tumor component showed the best performance for predicting the response of glioblastomas to chemoradiotherapy treatment and were significantly associated with *PI3K/AKT/mTOR* and apoptosis signaling

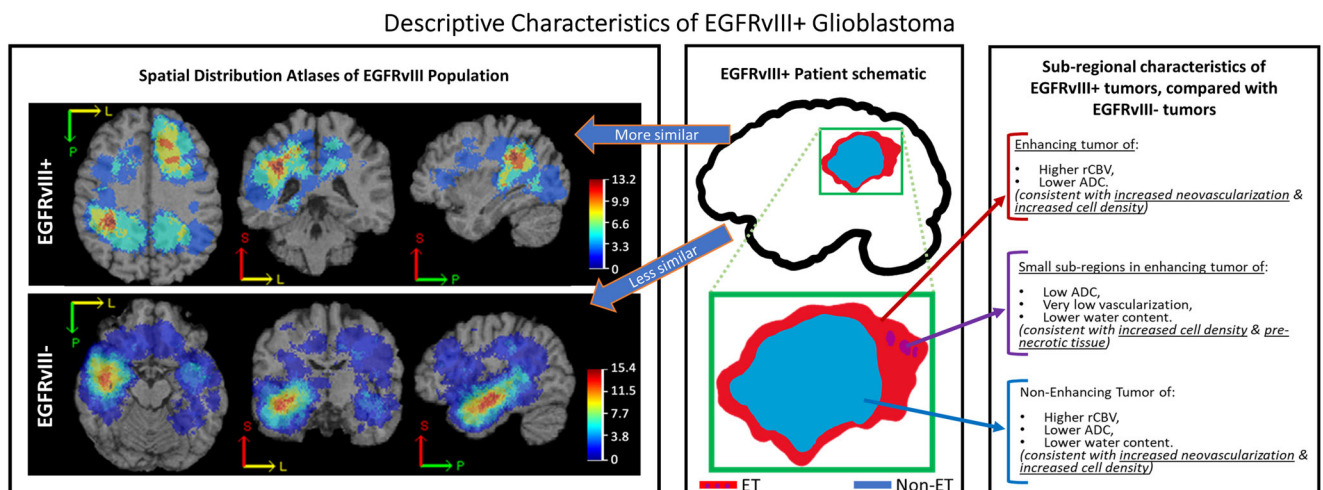

FIGURE 2: An illustration of descriptive characteristics of mutant EGFRvIII (EGFRvIII+) tumors (adopted from Ref. 104 with permission from the authors and the publisher; Oxford University Press, License No. 4636511399697).

pathways. The former pathway is involved in cell proliferation and survival, and the latter with cell death.¹¹⁶

MOLECULAR SUBTYPES. Gene expression profiling has revealed a convergence of the subtypes of glioblastoma into four expression-based molecular categories, namely, classical, neural, proneural, and mesenchymal subtypes with somatic alterations.³⁵ *PDGFRA* amplifications and *IDH1* and *TP53* mutations were the most frequently found in the proneural group, *EGFR* alterations were mostly present in the classical group, and *NF1* abnormalities were mainly categorized with mesenchymal GBM.³⁵ These glioblastoma subtypes respond differently to aggressive therapies and the survival benefit of the patient from these therapies varies based on these molecular classes. The mesenchymal and classical subtypes benefit the most from the aforementioned therapies than the proneural group.

Radiogenomic studies have shown differences in the imaging features among different molecular glioblastoma subtypes and have supported the hypothesis of specific phenotypic appearance of each subtype on MRI. The volume of CE tumor, volume of central necrosis, combined volume of CE and central necrosis, and the ratio of T₂-FLAIR to CE and necrosis were demonstrated to be significantly different in the mesenchymal subtype of glioblastoma, as compared with nonmesenchymal subtypes. The best predictor of mesenchymal subtype has been indicated to be a low-volume ratio of T₂ hyperintensity to CE and central necrosis.¹¹⁷ Proneural glioblastomas seem to appear with a significantly lower level of CE.^{111,118} The mesenchymal subtype indicates a lower level of nonenhanced tumor compared with other subtypes.¹¹¹ This finding has further been supported in other studies that report the mesenchymal subtype to be significantly correlated with minimum intensity in the edema region, the classic subtype to be associated with edge sharpness and intensity within necrosis and peritumoral edematous/tumor-infiltrated regions, in the classical tumors compared with mesenchymal subtype, lower intensity in the edematous/tumor-infiltrated region has been observed.¹¹⁹ Accordingly, features of edge complexity have been shown to significantly differentiate between mesenchymal and classical molecular subtypes.¹²⁰ The edematous/tumor-infiltrated volume and total tumor volume have been suggested as the best predictors of glioblastoma molecular subtypes.⁴⁰

None of the rCBV_{mean} or rCBV_{max} parameters calculated from DSC-MR images within the contrast-enhanced part of the lesion were correlated with the molecular subtypes. However, the combination of molecular classification with rCBV_{mean} could be highly predictive of the patient's overall survival.¹²¹ The added value of rCBV in the NE region (rCBV_{NER}) of the tumor to morphologic, clinical, and genomic markers for predicting the overall survival has been sought and shown to increase the predictive performance.¹²²

Considerations and Challenges of Radiogenomic Studies

Radiogenomic studies intend to contribute to overcoming the current issue of tissue sampling error, as they can radiographically assess the whole tumor extent. Nevertheless, there are multiple challenges that the scientific community should be taking into consideration, in order to lead to more repeatable, clinically relevant, and hence more impactful results.

Need for Ample and Diverse Data

Ample and, importantly, diverse data are required to allow identification of robust radiophenotypic patterns of specific molecular characteristics and produce generalizable biomarkers. Undeniably, this need becomes more apparent with the advent of deep learning methodologies, which need a vast amount of data to learn meaningful patterns. Such big numbers and diversity cannot be found within a single institution and, currently, can only be found in retrospective datasets pooled across multiple institutions. There are a few public multiinstitutional imaging datasets available via The Cancer Imaging Archive (TCIA, www.cancerimagingarchive.net)¹²³ that describe primarily data of standard clinical practice, as well as some clinical trial data, with corresponding molecular characterizations available in the National Cancer Institute's Genomic Data Commons portal (NCI GDC, <https://portal.gdc.cancer.gov/>), as well as corresponding comprehensive proteomic data in the Clinical Proteomic Tumor Analysis Consortium (CPTAC, proteomics.cancer.gov).¹²⁴ Results of various existing studies have been made available through the "Analysis Results" dashboard of the TCIA website (<https://wiki.cancerimagingarchive.net/display/DOI/TCIA+Analysis+Results>), enabling future studies to avoid repetition of the efforts and allow reproducibility. An example of such publicly-available results is the expert annotations of glioblastoma subregions,¹²⁵ which have formed the ground truth for the data of the TCGA-GBM¹²⁶ and TCGA-LGG¹²⁷ collections included in the International brain tumor segmentation (BraTS) challenge.^{125,128} However, data of standard clinical practice are typically heterogeneous in their acquisition protocol (in terms of both the type of modalities used and their resolution), as well as in the course of treatment followed, which make the data size smaller after inclusion criteria and appropriate curation applies. On the other hand, imaging data from clinical trials follow a standardized acquisition protocol,¹²⁹ albeit more difficult to be shared publicly due to data-ownership concerns.

Data Processing and Radiographic Feature Extraction

Various data-processing routines and varying parameterization of computational methods add to the challenge of identifying ample and diverse data, as further sources of variation in

quantitative analyses. In favor of reproducibility, appropriate comprehensive description of the methodological approaches used in radiogenomic studies, and their parameterization, should be at least documented if not distributed as open source implementations. This has been the primary aim of the international multiinstitutional effort described by the Image Biomarker Standardization Initiative (IBSI).¹³⁰ IBSI attempts to appropriately summarize the mathematical formulation of such computational parameters (eg, texture features), as well as document the minimum acceptable parameters that should be reported when such parameters are used in scientific studies, while accounting for the input modality.

The overarching goal of such methodological approaches is to extract comprehensive sets of computational parameters (ie, radiographic features) capturing both visual and subvisual cues of the underlying tissue structure and reflecting biological pathophysiology. The two main categories of features that are typically considered are based either on conventional radiomics or deep learning. Conventional radiomics have been primarily described by IBSI.¹³⁰ The underlying principle of deep-learning-based features is to learn patterns from large datasets and utilize them, for example, 1) as attention maps^{131,132} to adjust the classifier weights on particular image regions; 2) as additional input modalities; and 3) through transfer learning.¹³³

We note that numerous radiogenomic studies have been implementing well-known parameters for their individual studies. In favor of reproducibility, multiple open-source software toolkits have been developed and made available, facilitating the extraction of various quantitative image characteristics and offering the potential for harmonized processing pipelines. Example of such software tools include, but are not limited to, 3D Slicer (www.slicer.org),¹³⁴ PyRadiomics (www.radiomics.io/pyradiomics.html),¹³⁵ and the Cancer Image Phenomics Toolkit (CaPTk, www.cbica.upenn.edu/captk).¹³⁶

Curse of Dimensionality

It is commonly observed that the number of radiographic features can be significantly larger than the number of subjects involved in a study. This is expected to lead to a well-known issue in the domain of machine learning, overfitting the data used to train a machine-learning-based biomarker, therefore resulting in nongeneralizable results. This is not to say that the extraction of radiographic features should be limited, as the more comprehensive the panel of extracted radiographic features, the more comprehensive the characterization of the ROI. Nevertheless, this "curse of dimensionality" raises the need for appropriate crossvalidation and feature selection methods. Crossvalidation is a well-established way to provide unbiased performance estimates of a biomarker, quantitatively validate its generalization performance, and enable analysis of a given dataset as if independent retrospective and prospective cohorts existed, but in a more statistically robust manner by

randomly permuting across the provided dataset.¹³⁷ Feature selection results in ranking a large number of extracted features based on their descriptive/predictive power on the given dataset, while they account for feature collinearities and therefore redundancies.

Future Directions

Most radiogenomic studies have focused on predicting individual molecular characteristics from preoperative baseline scans. Taking into consideration that the concept of precision medicine is defined by precise molecular tumor characterization, these studies may be considered redundant for actual patient management, primarily for two reasons. First, in many cancers we note disruptions of multiple pathways (therefore associative multimutational status) for a single patient, instead of an individual molecular characteristic. Second, such radiogenomic studies revolve around precision medicine, whereas in most situations precise tumor characterization will occur anyway, histopathologically, after radiographically identifying a brain tumor suspected of being a glioblastoma.

On the other hand, it has become apparent that glioblastoma molecular characteristics show spatiotemporal heterogeneity, described by either loss of mutant expression at the time of progression¹³⁸ or after treatment, both following standard chemoradiation¹³⁹ and peptide vaccination,¹⁴⁰ creating an even further complicated picture.¹⁴¹ This is where radiogenomic studies could contribute.

Taking all the above into consideration, there is a need for future directions of radiogenomic studies focusing on the concept of personalized/adaptive medicine, instead of revolving around precision medicine. This would allow to potentially determine if baseline (developed in the primary tumor) radiophenotypes are preserved in follow-up scans irrespective of treatment, thereby recognizing the historic molecular profiling of recurrent tumors, or if there are radiophenotypical variations over time that would allow the noninvasive longitudinal monitoring of mutational status, thereby evaluating treatment response.

Exemplar computational studies have shown promise on training machine-learning-based models across multiple institutions without sharing patient data.^{142,143} Such distributed learning approaches could be investigated further in radiogenomic studies, thereby addressing the issue of identifying ample and diverse datasets while also overcoming the various data-ownership concerns, and facilitating the exploitation of the full potential of homogenized clinical trial data.

Finally, the bidisciplinary radiogenomic studies started to expand naturally towards synergistic analyses of radiographic, histopathologic, genetic, and clinical information. Such radiopatho-genomic analyses should speed up scientific discovery and lead to quantitative integrated evaluations of

patient data on multiple scales, with the intention of contributing towards improving personalized and precision medicine. These integrated diagnostic approaches could contribute to the specificity of radiophenotypes associated with distinct molecular signatures, that current radiogenomic studies have proved only for 2HG MRS.⁶⁴

Conclusion

Radiophenotypical (MRI) signatures can assist in tackling the spatiotemporal heterogeneity concern, as well as in detecting properties relating to tumor structure, perfusion/neoangiogenesis, cellular distribution/density, and metabolic processes. Mounting ongoing research, investigating the connections between radiographic signatures and underlying genetic changes in glioblastoma, have supported the idea that these alterations are followed by radiophenotypic manifestations. However, current findings are substantially divergent. The reason lies in 1) interpatient heterogeneity of glioblastoma; 2) the lack of large cohorts that can represent this heterogeneity; and 3) missing standardized multi-institutional guidelines for systematic image acquisition and analysis. With maturation of radiogenomic studies through incorporation of machine-learning methods for systematic and reproducible methods, there is a hope to find specific radiophenotypic models that reveal the Achilles heel of glioblastoma and encourage personalized targeted therapies.

Acknowledgment

Contract grant sponsor: NINDS/NIH; Contract grant number: R01NS042645; Contract grant sponsor: NCI/NIH; Contract grant number: U24CA189523; NCATS/NIH; Contract grant number: UL1TR001878; Contract grant sponsor: ITMAT of the University of Pennsylvania.

The authors thank Jessica Incmikoski for revision of the language.

References

- Davis ME. Glioblastoma: Overview of disease and treatment. *Clin J oncol Nurs* 2016;20:S2.
- Stupp R, Taillibert S, Kanner A, et al. Effect of tumor-treating fields plus maintenance temozolomide vs maintenance temozolomide alone on survival in patients with glioblastoma: A randomized clinical trial. *JAMA* 2017;318:2306–2316.
- Barnholtz-Sloan JS, Ostrom QT, Cote D. Epidemiology of Brain Tumors. *Neurol Clin* 2018;36:395–419.
- Wang Y, Jiang T. Understanding high grade glioma: Molecular mechanism, therapy and comprehensive management. *Cancer Lett* 2013; 331:139–146.
- Furnari FB, Fenton T, Bachoo RM, et al. Malignant astrocytic glioma: Genetics, biology, and paths to treatment. *Genes Dev* 2007;21: 2683–2710.
- Claes A, Idema AJ, Wesseling P. Diffuse glioma growth: A guerilla war. *Acta Neuropathol* 2007;114:443–458.
- Prados MD, Byron SA, Tran NL, et al. Toward precision medicine in glioblastoma: The promise and the challenges. *Neuro Oncol* 2015;17: 1051–1063.
- Gatenby RA, Grove O, Gillies RJ. Quantitative imaging in cancer evolution and ecology. *Radiology* 2013;269:8–14.
- Gerlinger M, Rowan AJ, Horswell S, et al. Intratumor heterogeneity and branched evolution revealed by multiregion sequencing. *N Engl J Med* 2012;366:883–892.
- Greaves M, Maley CC. Clonal evolution in cancer. *Nature* 2012; 481:306.
- Young JS, Prados MD, Butowski N. Using genomics to guide treatment for glioblastoma. *Pharmacogenomics* 2018;19:1217–1229.
- Louis DN, Perry A, Reifenberger G, et al. The 2016 World Health Organization classification of tumors of the central nervous system: A summary. *Acta Neuropathol* 2016;131:803–820.
- Fathi Kazerooni A, Nabil M, Zeinali Zadeh M, et al. Characterization of active and infiltrative tumorous subregions from normal tissue in brain gliomas using multiparametric MRI. *J Magn Reson Imaging* 2018;48: 938–950.
- Raptopoulos V, Tsai L. Introduction to radiogenomics. *Imaging in clinical oncology*. Berlin: Springer; 2018. p 71–78.
- Kuo MD, Jamshidi N. Behind the numbers: Decoding molecular phenotypes with radiogenomics—Guiding principles and technical considerations. *Radiology* 2014;270:320–325.
- Pinker K, Shitano F, Sala E, et al. Background, current role, and potential applications of radiogenomics. *J Magn Reson Imaging* 2018;47: 604–620.
- Nobusawa S, Watanabe T, Kleihues P, Ohgaki H. IDH1 mutations as molecular signature and predictive factor of secondary glioblastomas. *Clin Cancer Res* 2009;15:6002–6007.
- Ohgaki H, Kleihues P. The definition of primary and secondary glioblastoma. *Clin Cancer Res* 2013;19:764–772.
- Watanabe K, Tachibana O, Sato K, Yonekawa Y, Kleihues P, Ohgaki H. Overexpression of the EGF receptor and p53 mutations are mutually exclusive in the evolution of primary and secondary glioblastomas. *Brain Pathol* 1996;6:217–223.
- Kline CN, Joseph NM, Grenert JP, et al. Targeted next-generation sequencing of pediatric neuro-oncology patients improves diagnosis, identifies pathogenic germline mutations, and directs targeted therapy. *Neuro Oncol* 2016;19:699–709.
- Korshunov A, Ryzhova M, Hovestadt V, et al. Integrated analysis of pediatric glioblastoma reveals a subset of biologically favorable tumors with associated molecular prognostic markers. *Acta Neuropathol* 2015;129:669–678.
- Omuro AM, Faivre S, Raymond E. Lessons learned in the development of targeted therapy for malignant gliomas. *Molecular Cancer Therapeutics* 2007;6:1909–1919.
- Yap TA, Gerlinger M, Futreal PA, Pusztai L, Swanton C. Intratumor heterogeneity: Seeing the wood for the trees. *Sci Transl Med* 2012;4: 127ps110–127ps110.
- Dregely I, Prezzi D, Kelly-Morland C, Rocca E, Neji R, Goh V. Imaging biomarkers in oncology: Basics and application to MRI. *J Magn Reson Imaging* 2018;48:13–26.
- Zinn PO, Mahmood Z, Elbanan MG, Colen RR. Imaging genomics in gliomas. *Cancer J* 2015;21:225–234.
- Gillies RJ, Kinahan PE, Hricak H. Radiomics: Images are more than pictures, they are data. *Radiology* 2015;278:563–577.
- Napel S, Mu W, Jardim-Perassi BV, Aerts HJ, Gillies RJ. Quantitative imaging of cancer in the postgenomic era: Radio (geno) mics, deep learning, and habitats. *Cancer* 2018;124:4633–4649.
- Van Meter T, Dumur C, Hafez N, Garrett C, Fillmore H, Broaddus WC. Microarray analysis of MRI-defined tissue samples in glioblastoma reveals differences in regional expression of therapeutic targets. *Diagn Mol Pathol* 2006;15:195–205.
- Diehn M, Nardini C, Wang DS, et al. Identification of non-invasive imaging surrogates for brain tumor gene-expression modules. *Proc Natl Acad Sci U S A* 2008;105:5213–5218.

30. Pope WB, Chen JH, Dong J, et al. Relationship between gene expression and enhancement in glioblastoma multiforme: Exploratory DNA microarray analysis. *Radiology* 2008;249:268–277.
31. Kong D-S, Kim J, Lee I-H, et al. Integrative radiogenomic analysis for multicentric radiophenotype in glioblastoma. *Oncotarget* 2016;7:11526.
32. Nicolasilwan M, Hu Y, Yan C, et al. Addition of MR imaging features and genetic biomarkers strengthens glioblastoma survival prediction in TCGA patients. *J Neuroradiol* 2015;42:212–221.
33. Itakura H, Achrol AS, Mitchell LA, et al. Magnetic resonance image features identify glioblastoma phenotypic subtypes with distinct molecular pathway activities. *Sci Transl Med* 2015;7:303ra138–303ra138.
34. Rathore S, Akbari H, Rozycki M, et al. Radiomic MRI signature reveals three distinct subtypes of glioblastoma with different clinical and molecular characteristics, offering prognostic value beyond IDH1. *Sci Rep* 2018;8:5087.
35. Verhaak RG, Hoadley KA, Purdom E, et al. Integrated genomic analysis identifies clinically relevant subtypes of glioblastoma characterized by abnormalities in PDGFRA, IDH1, EGFR, and NF1. *Cancer Cell* 2010;17:98–110.
36. Zinn PO, Majadan B, Sathyan P, et al. Radiogenomic mapping of edema/cellular invasion MRI-phenotypes in glioblastoma multiforme. *PLoS One* 2011;6:e25451.
37. Zinn PO, Sathyan P, Mahajan B, et al. A novel volume-age-KPS (VAK) glioblastoma classification identifies a prognostic cognate microRNA-gene signature. *PLoS One* 2012;7:e41522.
38. Jamshidi N, Diehn M, Bredel M, Kuo MD. Illuminating radiogenomic characteristics of glioblastoma multiforme through integration of MR imaging, messenger RNA expression, and DNA copy number variation. *Radiology* 2013;270:1–2.
39. Colen RR, Wang J, Singh SK, Gutman DA, Zinn PO. Glioblastoma: Imaging genomic mapping reveals sex-specific oncogenic associations of cell death. *Radiology* 2014;275:215–227.
40. Grossmann P, Gutman DA, Dunn WD, Holder CA, Aerts HJ. Imaging-genomics reveals driving pathways of MRI derived volumetric tumor phenotype features in glioblastoma. *BMC Cancer* 2016;16:611.
41. Cui Y, Ren S, Tha KK, Wu J, Shirato H, Li R. Volume of high-risk intratumoral subregions at multi-parametric MR imaging predicts overall survival and complements molecular analysis of glioblastoma. *Eur Radiol* 2017;27:3583–3592.
42. Zinn PO, Hatami M, Youssef E, et al. Diffusion weighted magnetic resonance imaging radiophenotypes and associated molecular pathways in glioblastoma. *Neurosurgery* 2016;63:127–135.
43. Heiland DH, Simon-Gabriel CP, Demerath T, et al. Integrative diffusion-weighted imaging and radiogenomic network analysis of glioblastoma multiforme. *Sci Rep* 2017;7:43523.
44. Barajas Jr RF, Hodgson JG, Chang JS, et al. Glioblastoma multiforme regional genetic and cellular expression patterns: Influence on anatomic and physiologic MR imaging. *Radiology* 2010;254:564–576.
45. Heiland DH, Demerath T, Kellner E, et al. Molecular differences between cerebral blood volume and vessel size in glioblastoma multiforme. *Oncotarget* 2017;8:11083.
46. Kong D-S, Kim J, Ryu G, et al. Quantitative radiomic profiling of glioblastoma represents transcriptomic expression. *Oncotarget* 2018;9:6336.
47. Heiland DH, Mader I, Schlosser P, et al. Integrative network-based analysis of magnetic resonance spectroscopy and genome wide expression in glioblastoma multiforme. *Sci Rep* 2016;6:29052.
48. Sever R, Brugge JS. Signal transduction in cancer. *Cold Spring Harbor Perspect Med* 2015;5:a006098.
49. SongTao Q, Lei Y, Si G, et al. IDH mutations predict longer survival and response to temozolomide in secondary glioblastoma. *Cancer Sci* 2012;103:269–273.
50. Weller M, Felsberg J, Hartmann C, et al. Molecular predictors of progression-free and overall survival in patients with newly diagnosed glioblastoma: A prospective translational study of the German Glioma Network. *J Clin Oncol* 2009;27:5743–5750.
51. Hartmann C, Hentschel B, Wick W, et al. Patients with IDH1 wild type anaplastic astrocytomas exhibit worse prognosis than IDH1-mutated glioblastomas, and IDH1 mutation status accounts for the unfavorable prognostic effect of higher age: Implications for classification of gliomas. *Acta Neuropathol* 2010;120:707–718.
52. Chang P, Grinband J, Weinberg B, et al. Deep-learning convolutional neural networks accurately classify genetic mutations in gliomas. *Am J Neuroradiol* 2018;39:1201–1207.
53. Carrillo J, Lai A, Nghiemphu P, et al. Relationship between tumor enhancement, edema, IDH1 mutational status, MGMT promoter methylation, and survival in glioblastoma. *Am J Neuroradiol* 2012;33:1349–1355.
54. Hong EK, Choi SH, Shin DJ, et al. Radiogenomics correlation between MR imaging features and major genetic profiles in glioblastoma. *Eur Radiol* 2018;28:4350–4361.
55. Yamashita K, Hiwatashi A, Togao O, et al. MR imaging-based analysis of glioblastoma multiforme: Estimation of IDH1 mutation status. *Am J Neuroradiol* 2016;37:58–65.
56. Ellingson B, Lai A, Harris R, et al. Probabilistic radiographic atlas of glioblastoma phenotypes. *Am J Neuroradiol* 2013;34:533–540.
57. Altieri R, Zenga F, Ducati A, et al. Tumor location and patient age predict biological signatures of high-grade gliomas. *Neurosurg Rev* 2018;41:599–604.
58. Arita H, Kinoshita M, Kawaguchi A, et al. Lesion location implemented magnetic resonance imaging radiomics for predicting IDH and TERT promoter mutations in grade II/III gliomas. *Sci Rep* 2018;8:11773.
59. Tejada Neyra MA, Neuberger U, Reinhardt A, et al. Voxel-wise radiogenomic mapping of tumor location with key molecular alterations in patients with glioma. *Neuro Oncol* 2018;20:1517–1524.
60. Pope WB, Prins RM, Thomas MA, et al. Non-invasive detection of 2-hydroxyglutarate and other metabolites in IDH1 mutant glioma patients using magnetic resonance spectroscopy. *J Neuro Oncol* 2012;107:197–205.
61. Andronesi OC, Rapalino O, Gerstner E, et al. Detection of oncogenic IDH1 mutations using magnetic resonance spectroscopy of 2-hydroxyglutarate. *J Clin Invest* 2013;123:3659–3663.
62. Choi C, Ganji SK, DeBerardinis RJ, et al. 2-hydroxyglutarate detection by magnetic resonance spectroscopy in IDH-mutated patients with gliomas. *Nat Med* 2012;18:624.
63. Andronesi OC, Arrillaga-Romany IC, Ly KI, et al. Pharmacodynamics of mutant-IDH1 inhibitors in glioma patients probed by in vivo 3D MRS imaging of 2-hydroxyglutarate. *Nat Commun* 2018;9:1474.
64. Kickingereder P, Andronesi OC. Radiomics, metabolic, and molecular MRI for brain tumors. *Seminars in neurology*, vol. 38. Stuttgart, Germany: Thieme Medical Publishers; 2018. p 032–040.
65. Thon N, Kreth S, Kreth F-W. Personalized treatment strategies in glioblastoma: MGMT promoter methylation status. *Oncotargets Ther* 2013;6:1363.
66. Weller M, Stupp R, Reifenberger G, et al. MGMT promoter methylation in malignant gliomas: Ready for personalized medicine? *Nat Rev Neurol* 2010;6:39.
67. Minniti G, Lanzetta G, Scaringi C, et al. Phase II study of short-course radiotherapy plus concomitant and adjuvant temozolomide in elderly patients with glioblastoma. *Int J Radiat Oncol Biol Phys* 2012;83:93–99.
68. Wick W, Platten M, Meisner C, et al. Temozolomide chemotherapy alone versus radiotherapy alone for malignant astrocytoma in the elderly: The NOA-08 randomised, phase 3 trial. *Lancet Oncol* 2012;13:707–715.
69. Brandes AA, Franceschi E, Tosoni A, et al. MGMT promoter methylation status can predict the incidence and outcome of

- pseudoprogression after concomitant radiochemotherapy in newly diagnosed glioblastoma patients. *J Clin Oncol* 2008;26:2192–2197.
70. Ahn SS, Shin N-Y, Chang JH, et al. Prediction of methylguanine methyltransferase promoter methylation in glioblastoma using dynamic contrast-enhanced magnetic resonance and diffusion tensor imaging. *J Neurosurg* 2014;121:367–373.
 71. Rundle-Thiele D, Day B, Stringer B, et al. Using the apparent diffusion coefficient to identifying MGMT promoter methylation status early in glioblastoma: Importance of analytical method. *J Med Radiat Sci* 2015;62:92–98.
 72. Korfiatis P, Kline TL, Coufalova L, et al. MRI texture features as biomarkers to predict MGMT methylation status in glioblastomas. *Med Phys* 2016;43:2835–2844.
 73. Li Z-C, Bai H, Sun Q, et al. Multiregional radiomics features from multiparametric MRI for prediction of MGMT methylation status in glioblastoma multiforme: A multicentre study. *Eur Radiol* 2018;28:3640–3650.
 74. Kickingereder P, Neuberger U, Bonekamp D, et al. Radiomic subtyping improves disease stratification beyond key molecular, clinical, and standard imaging characteristics in patients with glioblastoma. *Neuro Oncol* 2017;20:848–857.
 75. Bae S, Choi YS, Ahn SS, et al. Radiomic MRI phenotyping of glioblastoma: improving survival prediction. *Radiology* 2018;289:797–806.
 76. Ellingson BM, Cloughesy TF, Pope WB, et al. Anatomic localization of O6-methylguanine DNA methyltransferase (MGMT) promoter methylated and unmethylated tumors: A radiographic study in 358 de novo human glioblastomas. *Neuroimage* 2012;59:908–916.
 77. Nazarenko I, Hede S-M, He X, et al. PDGF and PDGF receptors in glioma. *Upsala J Med Sci* 2012;117:99–112.
 78. Andrae J, Gallini R, Betsholtz C. Role of platelet-derived growth factors in physiology and medicine. *Genes Dev* 2008;22:1276–1312.
 79. Fleming TP, Saxena A, Clark WC, et al. Amplification and/or overexpression of platelet-derived growth factor receptors and epidermal growth factor receptor in human glial tumors. *Cancer Res* 1992;52:4550–4553.
 80. Bloch O, Lim M, Sughrue ME, et al. Autologous heat shock protein peptide vaccination for newly diagnosed glioblastoma: Impact of peripheral PD-L1 expression on response to therapy. *Clin Cancer Res* 2017;23:3575–3584.
 81. Gutman DA, Dunn WD, Grossmann P, et al. Somatic mutations associated with MRI-derived volumetric features in glioblastoma. *Neuroradiology* 2015;57:1227–1237.
 82. Hu LS, Ning S, Eschbacher JM, et al. Radiogenomics to characterize regional genetic heterogeneity in glioblastoma. *Neuro Oncol* 2016;19:128–137.
 83. Reardon DA, Turner S, Peters KB, et al. A review of VEGF/VEGFR-targeted therapeutics for recurrent glioblastoma. *J Natl Compr Cancer Netwk* 2011;9:414–427.
 84. Reardon DA, Wen PY, Desjardins A, Batchelor TT, Vredenburgh JJ. Glioblastoma multiforme: An emerging paradigm of anti-VEGF therapy. *Expert Opin Biol Ther* 2008;8:541–553.
 85. Shibuya M. Vascular endothelial growth factor (VEGF) and its receptor (VEGFR) signaling in angiogenesis: A crucial target for anti- and pro-angiogenic therapies. *Genes Cancer* 2011;2:1097–1105.
 86. Shergalis A, Bankhead A, Luesakul U, Muangsin N, Neamati N. Current challenges and opportunities in treating glioblastoma. *Pharmacol Rev* 2018;70:412–445.
 87. Beig N, Patel J, Prasanna P, et al. Radiogenomic analysis of hypoxia pathway is predictive of overall survival in glioblastoma. *Sci Rep* 2018;8:7.
 88. Beig N, Patel J, Prasanna P, et al. Radiogenomic analysis of hypoxia pathway reveals computerized MRI descriptors predictive of overall survival in glioblastoma. In: *Medical Imaging 2017: Computer-Aided Diagnosis*. Volume 10134: International Society for Optics and Photonics; 2017. p 101341U.
 89. Miller KJ, Berendsen S, Seute T, et al. Fractal structure in the volumetric contrast enhancement of malignant gliomas as a marker of oxidative metabolic pathway gene expression. *Transl Cancer Res* 2017;6:1275–1282.
 90. Ohgaki H, Kleihues P. Genetic pathways to primary and secondary glioblastoma. *The American Journal of Pathology* 2007;170:1445–1453.
 91. Huang PH, Xu AM, White FM. Oncogenic EGFR signaling networks in glioma. *Sci Signal* 2009;2:re6–re6.
 92. Xu H, Zong H, Ma C, et al. Epidermal growth factor receptor in glioblastoma. *Oncol Lett* 2017;14:512–516.
 93. Hatanpaa KJ, Burma S, Zhao D, Habib AA. Epidermal growth factor receptor in glioma: Signal transduction, neuropathology, imaging, and radioresistance. *Neoplasia* 2010;12:675–684.
 94. Westphal M, Maire CL, Lamszus K. EGFR as a target for glioblastoma treatment: An unfulfilled promise. *CNS Drugs* 2017;31:723–735.
 95. Zhu J-J, Wong E. Personalized medicine for glioblastoma: Current challenges and future opportunities. *Curr Mol Med* 2013;13:358–367.
 96. Lal A, Glazer CA, Martinson HM, et al. Mutant epidermal growth factor receptor up-regulates molecular effectors of tumor invasion. *Cancer Res* 2002;62:3335–3339.
 97. Okada Y, Hurwitz EE, Esposito JM, Brower MA, Nutt CL, Louis DN. Selection pressures of TP53 mutation and microenvironmental location influence epidermal growth factor receptor gene amplification in human glioblastomas. *Cancer Res* 2003;63:413–416.
 98. Aghi M, Gaviani P, Henson JW, Batchelor TT, Louis DN, Barker FG. Magnetic resonance imaging characteristics predict epidermal growth factor receptor amplification status in glioblastoma. *Clin Cancer Res* 2005;11:8600–8605.
 99. Bosnyák E, Michelhaugh SK, Klinger NV, et al. Prognostic molecular and imaging biomarkers in primary glioblastoma. *Clin Nucl Med* 2017;42:341.
 100. Bale TA, Jordan JT, Rapalino O, et al. Financially effective test-algorithm to identify an aggressive, EGFR-amplified variant of IDH-wildtype, lower-grade diffuse glioma. *Neuro Oncol* 2019;21:596–605.
 101. Arevalo-Perez J, Thomas A, Kaley T, et al. T1-weighted dynamic contrast-enhanced MRI as a noninvasive biomarker of epidermal growth factor receptor VIII status. *Am J Neuroradiol* 2015;36:2256–2261.
 102. Gupta A, Young R, Shah A, et al. Pretreatment dynamic susceptibility contrast MRI perfusion in glioblastoma: Prediction of EGFR gene amplification. *Clin Neuroradiol* 2015;25:143–150.
 103. Bakas S, Akbari H, Pisapia J, et al. In vivo detection of EGFRVIII in glioblastoma via perfusion magnetic resonance imaging signature consistent with deep peritumoral infiltration: The φ -index. *Clin Cancer Res* 2017;23:4724–4734.
 104. Akbari H, Bakas S, Pisapia JM, et al. In vivo evaluation of EGFRVIII mutation in primary glioblastoma patients via complex multiparametric MRI signature. *Neuro Oncol* 2018;20:1068–1079.
 105. Billello M, Akbari H, Da X, et al. Population-based MRI atlases of spatial distribution are specific to patient and tumor characteristics in glioblastoma. *NeuroImage Clin* 2016;12:34–40.
 106. Smith JS, Tachibana I, Passe SM, et al. PTEN mutation, EGFR amplification, and outcome in patients with anaplastic astrocytoma and glioblastoma multiforme. *J Natl Cancer Inst* 2001;93:1246–1256.
 107. Han F, Hu R, Yang H, et al. PTEN gene mutations correlate to poor prognosis in glioma patients: A meta-analysis. *OncoTargets Ther* 2016;9:3485.
 108. Koul D. PTEN signaling pathways in glioblastoma. *Cancer Biol Ther* 2008;7:1321–1325.
 109. Belden CJ, Valdes PA, Ran C, et al. Genetics of glioblastoma: A window into its imaging and histopathologic variability. *Radiographics* 2011;31:1717–1740.

110. Ma J, Benitez JA, Li J, et al. Inhibition of nuclear PTEN tyrosine phosphorylation enhances glioma radiation sensitivity through attenuated DNA repair. *Cancer Cell* 2019;35:504–518. e507.
111. Gutman DA, Cooper LA, Hwang SN, et al. MR imaging predictors of molecular profile and survival: Multi-institutional study of the TCGA glioblastoma data set. *Radiology* 2013;267:560–569.
112. Kickingereder P, Bonekamp D, Nowosielski M, et al. Radiogenomics of glioblastoma: Machine learning-based classification of molecular characteristics by using multiparametric and multiregional MR imaging features. *Radiology* 2016;281:907–918.
113. Verhaak RG. Moving the needle: Optimizing classification for glioma. *Sci Transl Med* 2016;8:350fs314–350fs314.
114. Liu TT, Achrol AS, Mitchell LA, et al. Magnetic resonance perfusion image features uncover an angiogenic subgroup of glioblastoma patients with poor survival and better response to antiangiogenic treatment. *Neuro Oncol* 2016;19:997–1007.
115. Dextraze K, Saha A, Kim D, et al. Spatial habitats from multiparametric MR imaging are associated with signaling pathway activities and survival in glioblastoma. *Oncotarget* 2017;8:112992–113001.
116. Beig N, Prasanna P, Hill V, et al. Radiogenomic characterization of response to chemo-radiation therapy in glioblastoma is associated with PI3K/AKT/mTOR and apoptosis signaling pathways. In: *Medical Imaging 2019: Computer-Aided Diagnosis*. Volume 10950: International Society for Optics and Photonics; 2019. p 109501B.
117. Naeini KM, Pope WB, Cloughesy TF, et al. Identifying the mesenchymal molecular subtype of glioblastoma using quantitative volumetric analysis of anatomic magnetic resonance images. *Neuro Oncol* 2013;15:626–634.
118. Macyszyn L, Akbari H, Pisapia JM, et al. Imaging patterns predict patient survival and molecular subtype in glioblastoma via machine learning techniques. *Neuro Oncol* 2015;18:417–425.
119. Gevaert O, Mitchell LA, Achrol AS, et al. Glioblastoma multiforme: Exploratory radiogenomic analysis by using quantitative image features. *Radiology* 2014;273:168–174.
120. Czarnek NM, Clark K, Peters KB, Collins LM, Mazurkowski MA. Radiogenomics of glioblastoma: A pilot multi-institutional study to investigate a relationship between tumor shape features and tumor molecular subtype. In: *Medical Imaging 2016: Computer-Aided Diagnosis*. Volume 9785: International Society for Optics and Photonics; 2016. p 97850V.
121. Jain R, Poisson L, Narang J, et al. Genomic mapping and survival prediction in glioblastoma: Molecular subclassification strengthened by hemodynamic imaging biomarkers. *Radiology* 2013;267:212–220.
122. Jain R, Poisson LM, Gutman D, et al. Outcome prediction in patients with glioblastoma by using imaging, clinical, and genomic biomarkers: Focus on the nonenhancing component of the tumor. *Radiology* 2014;272:484–493.
123. Clark K, Vendt B, Smith K, et al. The Cancer Imaging Archive (TCIA): Maintaining and operating a public information repository. *J Digit Imaging* 2013;26:1045–1057.
124. Edwards NJ, Oberti M, Thangudu RR, et al. The CPTAC data portal: A resource for cancer proteomics research. *J Proteome Res* 2015;14:2707–2713.
125. Bakas S, Akbari H, Sotiras A, et al. Advancing the cancer genome atlas glioma MRI collections with expert segmentation labels and radiomic features. *Sci Data* 2017;4:170117.
126. Scarpace L, Mikkelsen L, Cha T, et al. Radiology data from the cancer genome atlas glioblastoma multiforme [TCGA-GBM] collection. *Cancer Imaging Arch* 2016;11.
127. Pedano N, Flanders A, Scarpace L, et al. Radiology data from the cancer genome atlas low grade glioma [TCGA-LGG] collection. *Cancer Imaging Arch* 2016.
128. Menze BH, Jakab A, Bauer S, et al. The multimodal brain tumor image segmentation benchmark (BRATS). *IEEE Trans Med Imaging* 2014;34:1993–2024.
129. Goldmacher G, Ellingson B, Boxerman J, Barboriak D, Pope W, Gilbert M. Standardized brain tumor imaging protocol for clinical trials. *Am J Neuroradiol* 2015;36:E65–E66.
130. Zwanenburg A, Leger S, Vallières M, Löck S. Image biomarker standardisation initiative. *arXiv preprint arXiv:161207003* 2016.
131. Xu K, Ba J, Kiros R, et al. Show, attend and tell: Neural image caption generation with visual attention. *arXiv preprint arXiv:150203044* 2015.
132. Wang F, Jiang M, Qian C, et al. Residual attention network for image classification. In: *Proceedings of the IEEE Conference on Computer Vision and Pattern Recognition*; 2017. p 3156–3164.
133. Burke LA, Hutchins HM. Training transfer: An integrative literature review. *Hum Resource Dev Rev* 2007;6:263–296.
134. Fedorov A, Beichel R, Kalpathy-Cramer J, et al. 3D Slicer as an image computing platform for the Quantitative Imaging Network. *Magn Reson Imaging* 2012;30:1323–1341.
135. Van Griethuysen JJ, Fedorov A, Parmar C, et al. Computational radiomics system to decode the radiographic phenotype. *Cancer Res* 2017;77:e104–e107.
136. Davatzikos C, Rathore S, Bakas S, et al. Cancer imaging phenomics toolkit: Quantitative imaging analytics for precision diagnostics and predictive modeling of clinical outcome. *J Med Imaging* 2018;5:011018.
137. Duda RO, Hart PE, Stork DG. *Pattern classification*. Hoboken, NJ: John Wiley & Sons; 2012.
138. Niclou SP. *Gauging heterogeneity in primary versus recurrent glioblastoma*. Oxford, UK: Oxford University Press; 2015.
139. van den Bent MJ, Gao Y, Kerkhof M, et al. Changes in the EGFR amplification and EGFRvIII expression between paired primary and recurrent glioblastomas. *Neuro Oncol* 2015;17:935–941.
140. Gedeon PC, Choi BD, Sampson JH, Bigner DD. Rindopepimut: Anti-EGFRvIII peptide vaccine, oncolytic. *Drugs Future* 2013;38:147.
141. Gan HK, Cvrljevic AN, Johns TG. The epidermal growth factor receptor variant III (EGFRvIII): Where wild things are altered. *FEBS J* 2013;280:5350–5370.
142. Sheller MJ, Reina GA, Edwards B, Martin J, Bakas S. Multi-institutional deep learning modeling without sharing patient data: A feasibility study on brain tumor segmentation. In: *International MICCAI Brainlesion Workshop*. Berlin: Springer; 2018. p 92–104.
143. Chang K, Balachandar N, Lam C, et al. Distributed deep learning networks among institutions for medical imaging. *J Am Med Inform Assoc* 2018;25:945–954.